## An Unusual Cause of Gastrointestinal Bleeding: Blister Pack

Ömer Başar<sup>1</sup>, Yaşar Tuna<sup>1</sup>, Fuat Ekiz<sup>2</sup>, Halil Erbiş<sup>3</sup>

A 67-year-old man was admitted to the hospital with a history of epigastric pain for the previous two weeks and black stools for the previous week. He had a longterm history of hypertension and was receiving atenolol 50 mg daily. On physical examination he had abdominal tenderness in the epigastrium, and rectal examination revealed melena. Laboratory findings were normal except for the presence of hypochromic anemia with a hemoglobin level of 11.7 g/dl and a mean corpuscular volume of 77.0 fl. Upper gastrointestinal endoscopy revealed fresh and digested blood in the body of the stomach and a sharp-angled foreign body in the antrum (Figure 1). This was grasped and manipulated with a snare. Upon removal from the patient it was realized that the object was a one-tablet section of a blister pack (Figure 2). The patient recalled having inadvertently swallowed his antihypertensive tablet without removing it from its blister pack approximately 15 days before.

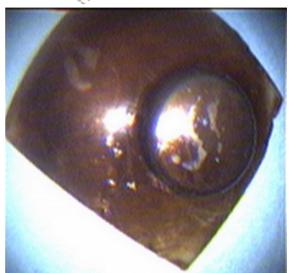

Figure 2. A one-tablet section of a blister pack

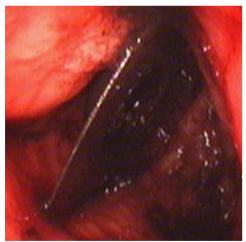

**Figure 1.** Upper gastrointestinal endoscopy revealed fresh and digested blood in the body of the stomach and a sharp-angled foreign body in the antrum

<sup>1</sup>Akdeniz University School of Medicine, Department of Gastroenterology, Antalya, Turkey, <sup>2</sup>Dışkapı Yıldırım Beyazıt Education and Research Hospital, Department of Gastroenterology, Ankara, Turkey, <sup>3</sup>Pamukkale University School of Medicine, Department of Gastroenterology, Denizli, Turkey

Received: 14.07.2012, Accepted: 14.09.2012

Correspondence: Ömer Başar, M. D. Karargahtepe mah, Çamaltı sokak 41/3, 06120, Keçiören, Ankara, Turkey E-mail: basaromer@hotmail.com Telephone: +90-312-5962911